TECHNICAL NOTE ARTICLE

Arthroscopic Bridge Technique for PCL Avulsion: Surgical Technique and Key Points

Seyed Taghi Nourbakhsh, MD; Fateme Bahramian, MSc; Zohreh Zafarani, MD; Ardeshir Alidousti, Medical Student; Hamidreza Aslani, MD

Research performed at Knee and Sport Medicine Research and Education Center, Milad Hospital, Tehran, Iran

Received: 15 June 2016 Accepted: 10 September 2016

Abstract

This study describes all-arthroscopic fixation of the posterior cruciate ligament avulsion fracture using 'suture bridge technique'. We used this technique in 3 consecutive patients. All were satisfied and returned to the activities prior to injury. This technique can be considered as a safe and effective method for fixation of PCL avulsion, which allows active mobilization with lowered risk of complications.

Keywords: Arthroscopic bridge technique, Avulsion, Posterior cruciate ligament, Repair

Introduction

The posterior cruciate ligament (PCL) is the main static stabilizer of the knee (1-3). The incidence of PCL injury varies between 1% to 44% among all knee ligament injuries (4-6). PCL avulsion occurs in the setting of high-energy trauma, motorcycle accidents, and occasionally in lower-energy sports-related injuries in young and active individuals (5).

Knee arthroscopy is recommended prior to fixing the fragment in order to evaluate the accompanying intraarticular injuries. Several techniques have been described for the fixation of a PCL avulsion fracture. With the posterior open approach, there is a risk of neurovascular injury (6-8). A whole arthroscopic procedure has been described by Dr. Dinshaw Pardiwala in VuMedi that was also presented in Osaka Congress in 2009. This current technique is both diagnostic and therapeutic, which allows good reduction of the fragment with lower complication rate.

We believe that a complete arthroscopic procedure is an effective and safe method in fixing the PCL avulsion fracture. This paper describes this technique and presents the results of our patients after this type of surgery.

Materials and Methods

Three consecutive patients with the diagnosis of PCL avulsion fracture were operated using the arthroscopic assisted technique.

Surgical technique and the key points

Arthroscopy starts from the anterolateral portal. The hematoma is washed out via anterolateral portal using the gravity for the irrigation inside the knee, The sloppy ACL sign and significant PCL laxity are common arthroscopic findings. With the use of a high anteromedial portal, synovium of the intercondylar notch is shaved and the intervening fat between the ACL and PCL is partially removed. At this time, any concomitant meniscal and chondral injury is evaluated and managed.

Once the posteromedial compartment is visualized, a high posteromedial portal is created. Using the shaver, the posterior aspect of the PCL and the posterior joint capsule are separated to create a working space. To do this, a low posteromedial portal is created and a 6 mm cannula is inserted. A switching stick is passed through the high posteromedial portal and the arthroscope is moved to this

Corresponding Author: Hamidreza Aslani, Shahid Beheshti University of Medical Sciences, Knee and Sport Medicine Education and Research Center, Tehran, Iran Email: hraslani@yahoo.com



THE ARCHIVES OF BONE AND JOINT SURGERY. ABJS.MUMS.AC.IR VOLUME 4. NUMBER 4. OCTOBER 2016

ARTHROSCOPIC BRIDGE TECHNIQUE FOR PCL AVULSION: SURGICAL TECHNIQUE AND KEY POINTS

portal. Using the high posteromedial portal for visualization and the low posteromedial and anteromedial portals as the working portals, a plane is developed between the posterior aspect of the PCL and the posterior joint capsule.

After identifying the bone fragment, two 4.5 mm bone tunnels is created using the PCL tibial guide from 2-3 cm inferior and medial to the tibial tubercle exiting from inferomedial and inferolateral of the PCL tibial fossa and 25 mm below the joint line. To do this, the PCL guide is passed through the anteromedial portal to the space between the PCL and the posterior joint capsule.

Once the tunnels are created, bone fragment is fixed using the suture bridge. A suture is passed round the bone-ligament junction. This is done by passing each end of a single strand suture from the anteromedial portal to be retrieved through the low posteromedial portal. Then a sliding knot is used to create the loop and bridge and several half hitches are done to create the 'suture bridge'. Our preference for the length of the suture bridge is reaching to close to the lower part of avulsed bone fragment and try to avoid too short or too long suture bridge [Figure 1].

Then 2 lasso wire (ARTHREX) are passed through the tunnels to retrieve the 2 limbs of the suture and pass through the 2 tunnels each containing one limb of the suture. Traction is applied to the suture while anterior drawer is applied to the tibia and reduction is checked under direct visualization. Then the suture is tied over the anterior tibia [Figure 2; 3]. Reduction of the PCL fragment is also checked by fluoroscopy. After closing the incisions, the limb is placed in a long leg brace with a small pillow under the lower leg to support the lower leg against gravity [Figure 4]. Isometric quadriceps exercise is started the day after surgery and range of motion can be started about 2 weeks after surgery.

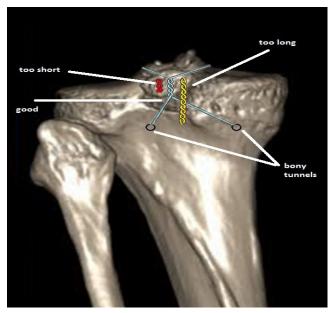

Figure 1. It shows the proper length of the suture bridge.

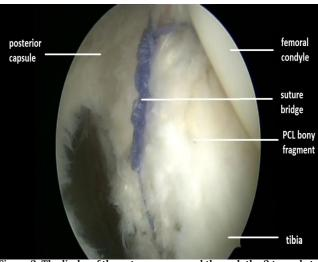

Figure 2. The limbs of the suture are passed through the 2 tunnels to exert traction on the bone fragment.

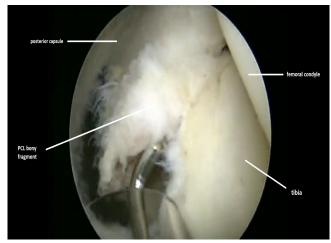

Figure 3. Reduction is checked under direct visualization.

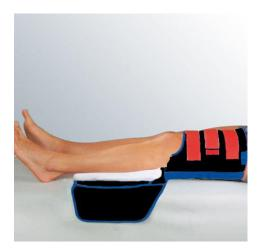

Figure 4. The limb is placed in a long leg brace with a small pillow under the lower leg to support the lower leg against gravity.

THE ARCHIVES OF BONE AND JOINT SURGERY. ABJS.MUMS.AC.IR VOLUME 4. NUMBER 4. OCTOBER 2016

ARTHROSCOPIC BRIDGE TECHNIQUE FOR PCL AVULSION: SURGICAL TECHNIQUE AND KEY POINTS

Discussion

Conservative treatment of PCL avulsion does not reestablish the biomechanics of the knee joint (2, 9). Yang et al. used the open methods and reported good results (10). Many other reports used cannulated screws describing the risk of damage to the posterior elements and the neurovascular structures (11-13). Since it is recommended to perform a simultaneous diagnostic arthroscopy, we believe that an all-arthroscopic surgery is a safe and effective method in the fixation of the PCL avulsion fracture. With this technique, there is no need to change the position and setup. Yet, no neurovascular injury has been reported with this technique. In addition, the risk of damage to the posterior structures is lowered when an arthroscopic bridge technique is used for the repair of the PCL avulsion. This is a safe and secure technique that allows patients to start full early range of motion and power. However, the limitations of this technique are the need for high-tech devices, and expertise in arthroscopy of the knee.

In conclusion, it seems that an arthroscopic bridge technique is likely to provide good and acceptable results with anatomical reduction of the fragment while it is a safe and effective method. Moreover, the arthroscopic bridge technique minimizes the risk of neurovascular injuries.

Seyed Taghi Nourbakhsh MD Fateme Bahramian MSc Zohreh Zafarani MD Knee and Sport Medicine Research and Education Center, Milad Hospital, Tehran, Iran

Ardeshir Alidousti Medical Student Medical Student Hormozgan University of Medical Sciences, Knee and Sport Medicine Research and Education Center, Milad Hospital, Tehran, Iran

Hamidreza Aslani MD Shahid Beheshti University of Medical Sciences, Knee and Sport Medicine Education and Research Center, Tehran, Iran

References

- 1. Trickey E. Rupture of the posterior cruciate ligament of the knee. J Bone Joint Surge Br. 1968;50(2):334-41.
- 2. Meyers M. Isolated avulsion of the tibial attachment of the posterior cruciate ligament of the knee. J Bone Joint Surg Am. 1975;57(5):669-72.
- 3. Rosenthal MD, Rainey CE, Tognoni A, Worms R. Evaluation and management of posterior cruciate ligament injuries. Physical Therapy in Sport. 2012;13(4):196-208.
- 4. Miyasaka K, Daniel D, Stone M, Hirshman P. The incidence of knee ligament injuries in the general population. Am J Knee Surg. 1991;4(1):3-8.
- 5. Schulz M, Russe K, Weiler A, Eichhorn H, Strobel M. Epidemiology of posterior cruciate ligament injuries. Archives of orthopaedic and trauma surgery. 2003;123(4):186-91.
- Fanelli GC. Posterior cruciate ligament injuries in trauma patients. Arthroscopy: The Journal of Arthroscopic & Related Surgery. 1993;9(3):291-4.
- 7. Fanelli GC. Posterior cruciate ligament rehabilitation: how slow should we go? Arthroscopy: The Journal of Arthroscopic & Related Surgery. 2008;24(2):234-5.
- Arthroscopic & Related Surgery. 2008;24(2):234-5.

 8. Lopez-Vidriero E, Simon DA, Johnson DH. Initial evaluation of posterior cruciate ligament injuries: history, physical examination, imaging studies, surgical

- and nonsurgical indications. Sports medicine and arthroscopy review. 2010;18(4):230-7.
- Kakarlapudi TK, Bickerstaff DR. Topic in Review: Knee instability: isolated and complex. Western Journal of Medicine. 2001;174(4):266.
- 10. Yang C-K, Wu C-D, Chih C-J, Wei K-Y, Su C-C, Tsuang Y-H. Surgical treatment of avulsion fracture of the posterior cruciate ligament and postoperative management. Journal of Trauma and Acute Care Surgery. 2003;54(3):516-9.
- 11. Espejo-Baena A, López-Arévalo R, Urbano V, Montañez E, Martín F. Arthroscopic repair of the posterior cruciate ligament: Two techniques. Arthroscopy: The Journal of Arthroscopic & Related Surgery. 2000;16(6):656-60.
- 12. Shino K, Nakata K, Mae T, Yamada Y, Shiozaki Y, Toritsuka Y. Arthroscopic fixation of tibial bony avulsion of the posterior cruciate ligament. Arthroscopy: The Journal of Arthroscopic & Related Surgery. 2003;19(2):1-5.
- 13. Veselko M, Saciri V. Posterior approach for arthroscopic reduction and antegrade fixation of avulsion fracture of the posterior cruciate ligament from the tibia with cannulated screw and washer. Arthroscopy: The Journal of Arthroscopic & Related Surgery. 2003;19(8):916-21.